



















Iridology Vs Sclerology

The Iris tells Genetics and the health History of the body. The Sclera is more fluid and changes quickly, indicating more what is going on presently.

Hence, they complement each other nicely.

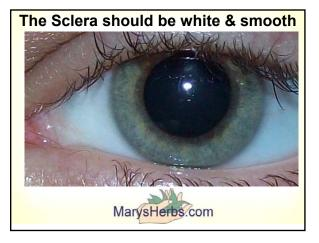

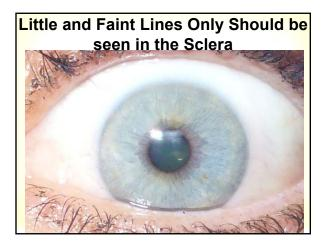

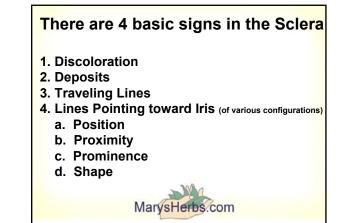

There are 4 basic signs in the Sclera 1. Discoloration 2. Deposits 3. Traveling Lines 4. Lines Pointing toward Iris (of various configurations) a. Position b. Proximity c. Prominence d. Shape MarysHerbs.com

Discoloration •Brown – toxic liver – melanin deposits – Chronic infection – WORK WITH LIVER •Yellow – jaundice – bilirubin – WORK WITH LIVER •Gray – not enough oxygen – Tissue Changes •Red Wash – heart ~ outer = physical; inner = emotional •Pink -- Alkalosis – Work with pH •Blue – Normal in babies under 3 months, Older; lacking oxygen, iron deficiency and Venus congestion – Work with circulation and blood

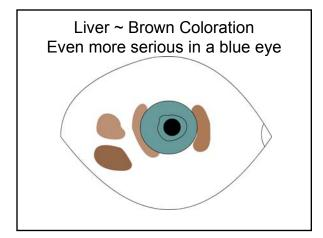

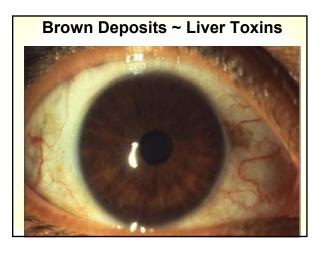

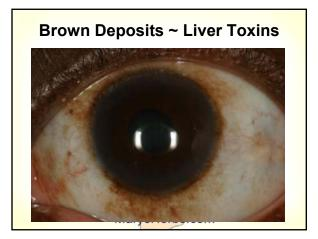

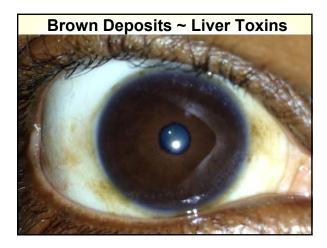

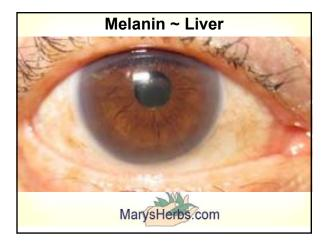

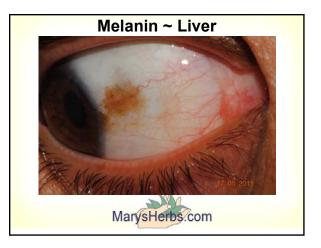

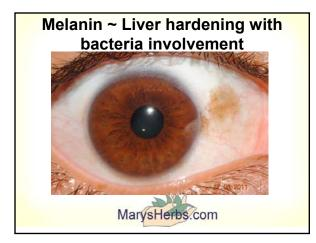

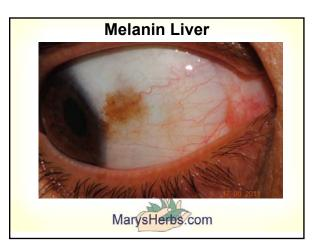

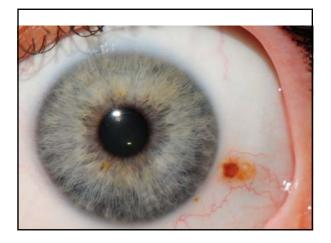

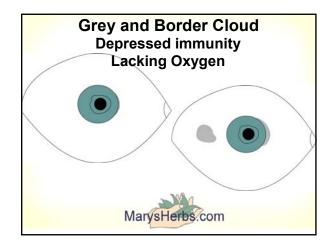

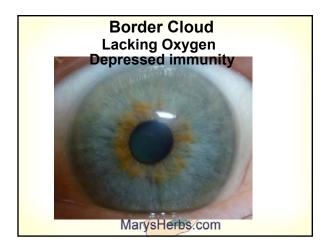

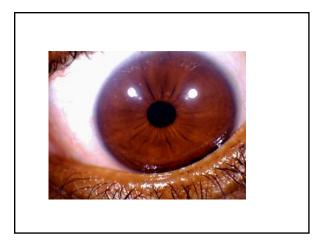

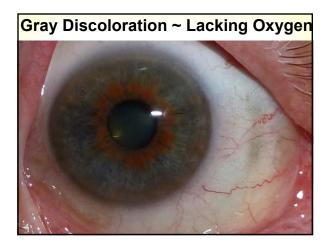

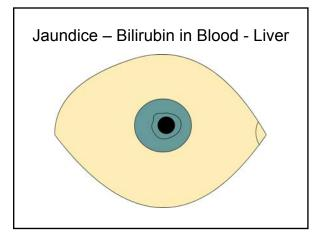

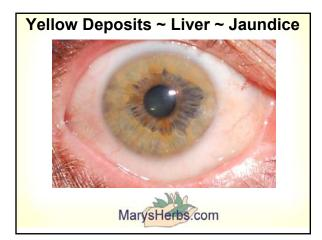

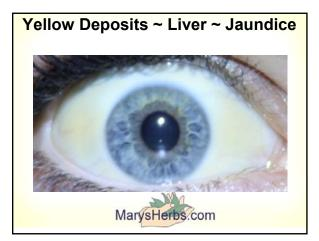

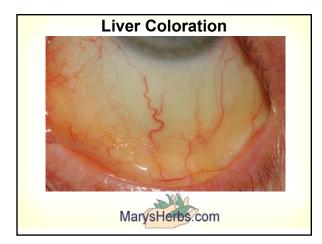

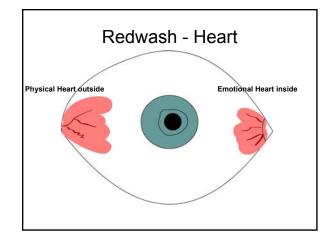

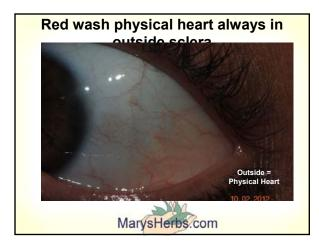

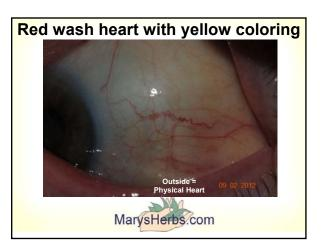

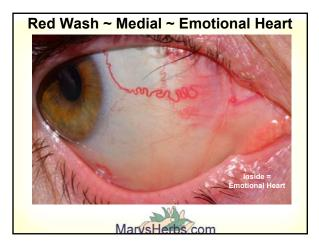

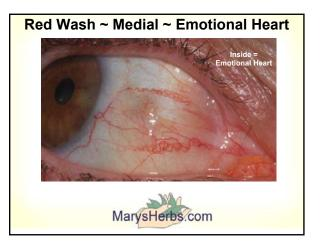

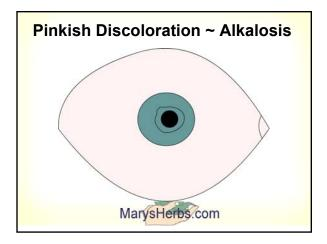

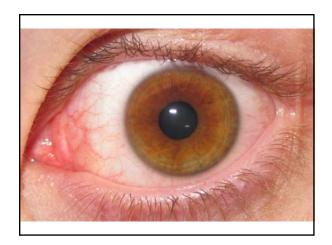

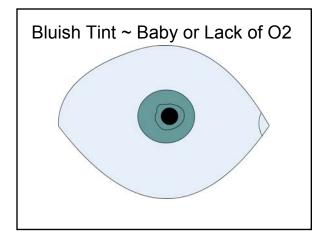

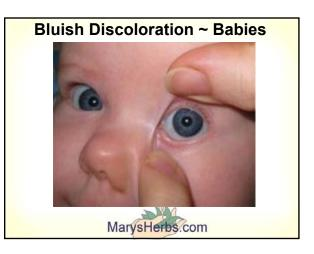

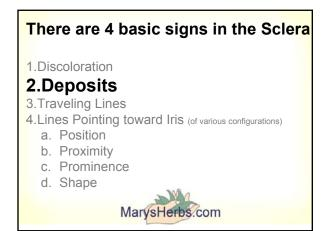

Deposits Pinguecula \piŋ-ˈgwek-yə-lə\ – Fatty

deposit in the sclera indicating poor digestion of fats.... Usually due to liver and/or gallbladder.

Pterygium \te- 'rij-ē-əm\ – A benign tissue growth of the conjunctiva which sometimes spreads over the Iris. (Look if fed by blood vessels) ... An irritant...possibly pH MarysHerbs.com

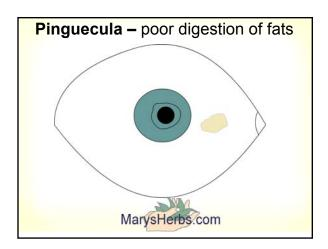

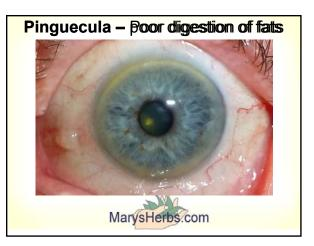

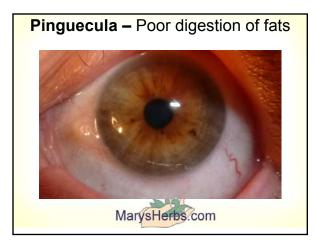

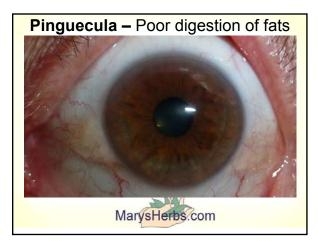

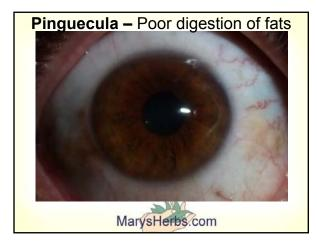

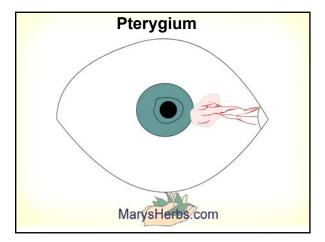

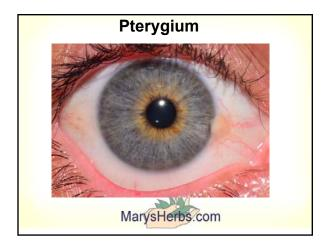

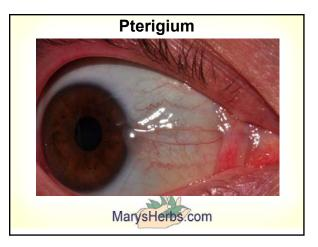

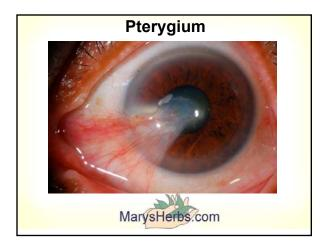

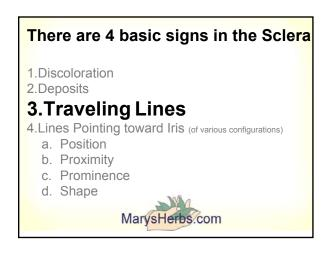

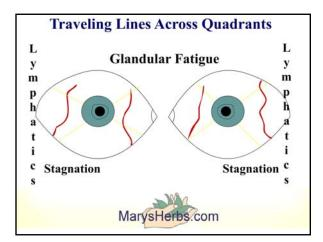

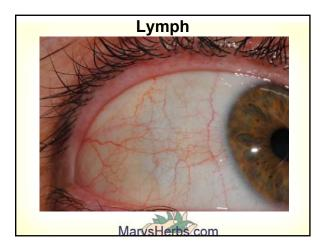

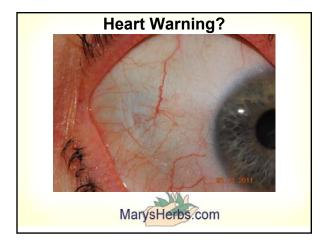

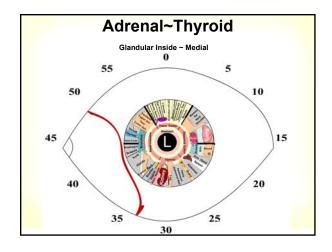

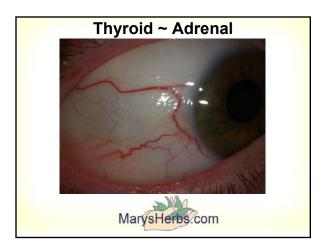

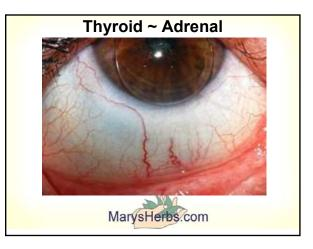

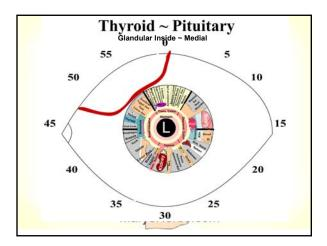

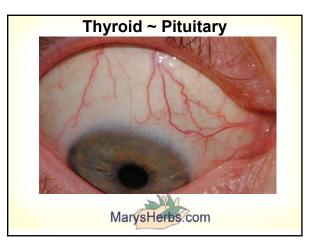

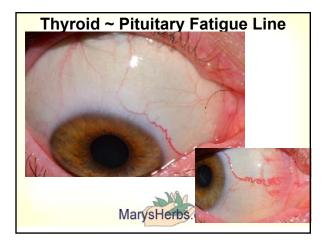

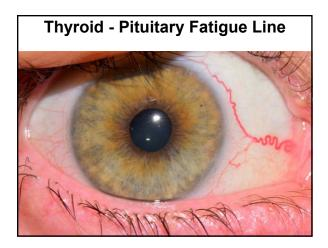

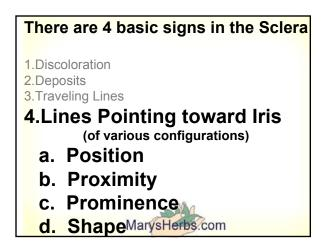



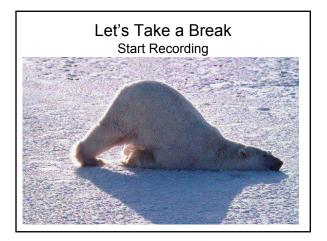

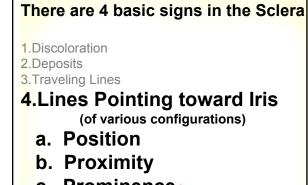

- c. Prominence
- d. ShapeMarysHerbs.com

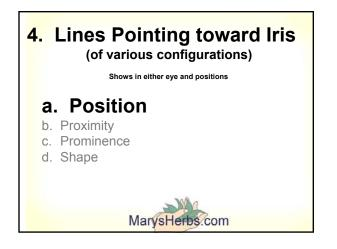

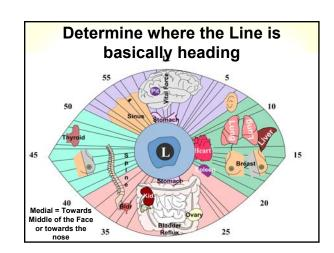

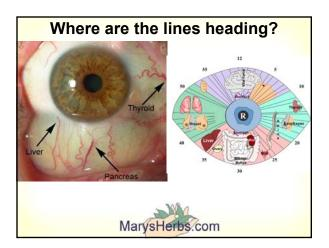

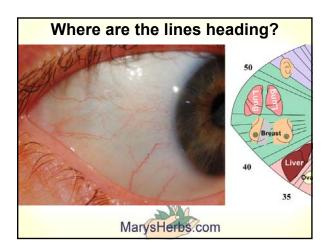

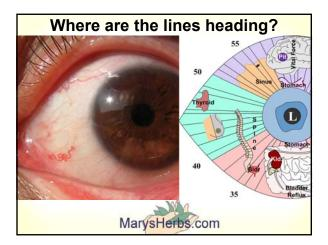

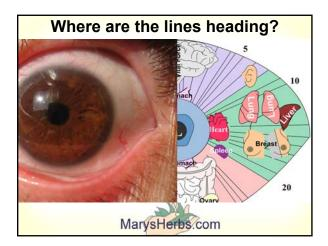

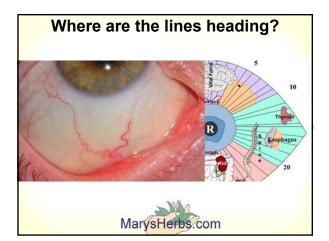

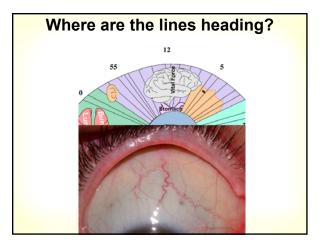

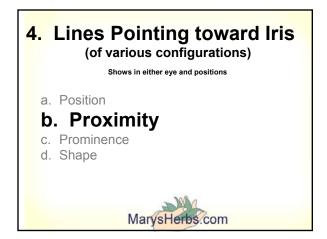

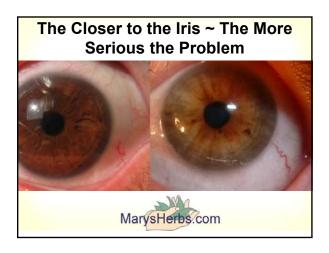

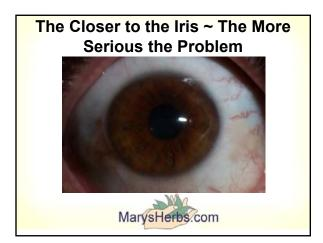

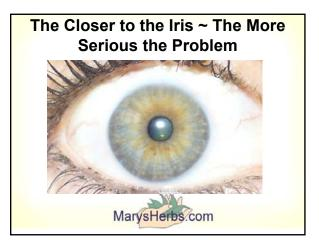

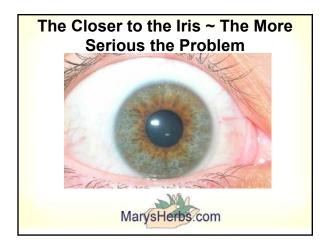



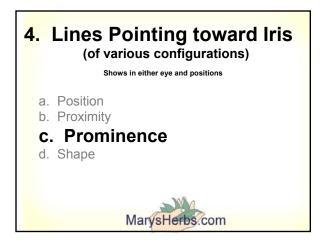

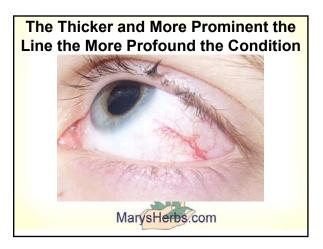

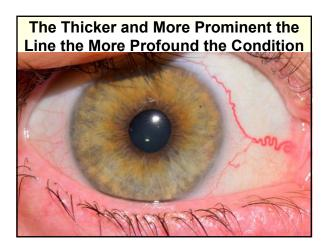

The Thicker and More Prominent the Line the More Profound the Condition



































































































































